

Lipomatous variant of angiomfibroblastoma-like tumor in male through fine needle aspiration

“False positive just is in the eye of the beholder”

Canberk S¹

¹Department of Cytopathology and Pathology, Haydarpasa Education and Research Hospital

Received: February 2015/ Published: April 2015

Corresponding author:

Sule Canberk

Haydarpasa Education and Research Hospital, Tibbiye caddesi no:40, Uskudar/Istanbul-Turkey
sulecanberk@icloud.com

ABSTRACT

Angiomfibroblastoma-like tumor of male is an extremely rare benign mesenchymal tumor. It commonly occurs in middle-age and is mainly localized in the inguinoscrotal region. It is originated from perivascular stem cells and has the capacity of lipoid and myofibroblastic differentiation that may allow the observation of lipomatous differentiation. We report a case of lipomatous variant of angiomfibroblastoma-like tumor of male using fine needle aspiration biopsy from the scrotal region of a 53 years-old man. Differential diagnosis could be a real bane for the pathologist in this particular variant. This diagnose should be kept in mind to prevent overlapping with the malignant lipomatous tumors.

Key-words: Angiomfibroblastoma-like tumor of male; cellular fibroma; lipomatous variant; fine needle aspiration

BACKGROUND

Cellular angiofibroma also known as angiomyofibroblastoma-like tumor (AMF-like) is a rare benign mesenchymal tumor; which is characterized by subcutaneous tissue of pelvic region of middle-aged female and male population¹. This tumor is mainly composed of two distinct components: spindle cell and prominent blood vessels¹. However, subtle and ordinary morphology may cause significantly pervasive differential diagnosis. The precise histogenesis of AMF-like tumor is still elusive, nonetheless, perivascular pluripotential stem cells that reinforces the myoepithelial or fatty transformation is the most suggested theory²⁻⁴. Based on the theory, lipomatous variant is proposed by Laskin et al in 1997³⁻⁴. As a third component, lipomatous differentiation poses the differential diagnosis of AMF-like tumor even complicated.

This manuscript reports a false positive case focusing the difficulties on making the correct diagnosis in this rare cytological entity.

CASE REPORT

The patient was a 53 years old man presenting a subcutaneous mass of 12 cm in size that extended from right gluteus maximus to scrotum. Physical examination and ultrasonographic findings revealed a mobile vaguely delineated mass and the preliminary diagnosis made by radiologist and clinicians was “suspicious for sarcoma”.

Three samples were taken with fine needle aspiration cytology (FNAC) by using a 25 gauge needle, and adequacy was assessed with Diff-quick stain. The other slides were immediately fixed with alcohol solution and stained with PAP EA 50. The remaining material used for cell-block preparation.

Under microscopic evaluation, smears were cellular resembling a lipomatous neoplasm, with groups of adipocytes having a single

peripherically located nucleus with a large inclusion and multiple vacuoles in the cytoplasm scalloping the nuclei with a thin capillary network (**Fig.1** and **2**). Interestingly fibrotic and collagenous stromal fragments were remarkable in some areas of the slides (**Fig.3**).

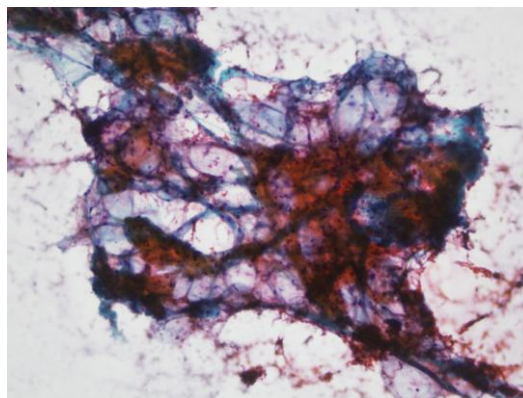

Fig.1 Admixture of lipocytes and multivacuolated lipoblasts with a thin capillary network. x400. PAP EA50 stain.

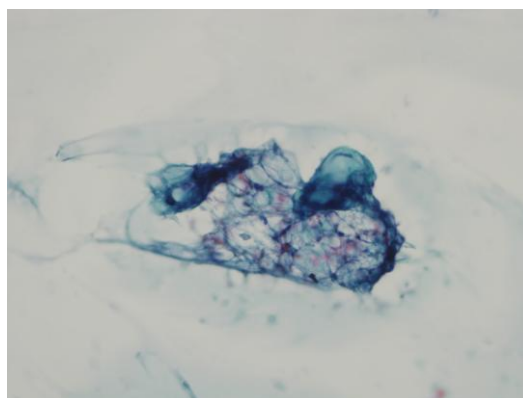

Fig.2 Note the atypical lipoblasts shows scalloped, hyperchromatic prominent nuclei with a variable size multivacuolation in cytoplasm. x600. PAP EA50 stain.

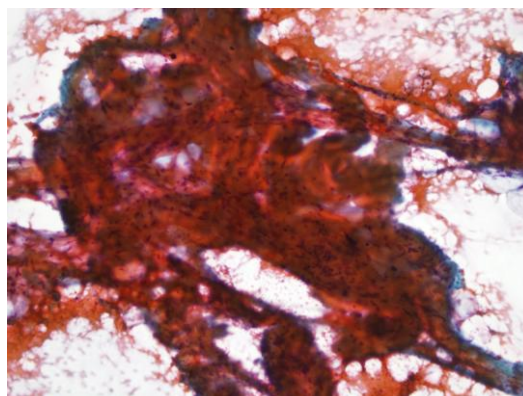

Fig.3 Significant amount of fibrotic, collagenous stromal fragments were seen in the background. x400. PAP EA50 stain.

Cell-block preparations consisted of blood clot and no lesional cells were observed. FNAC diagnosis was “atypical lipomatous tumor” based on the cell population, clinical/radiologic findings and superficial localization.

Surgical excision was performed. Macroscopically the tumor was well-circumscribed, showing multinodular appearance of edematous and collagenous stroma. The tumor includes two types of components: short spindle cell fascicles lacking any particular pattern and evenly distributed vessels without any branching pattern (**Fig.4**).

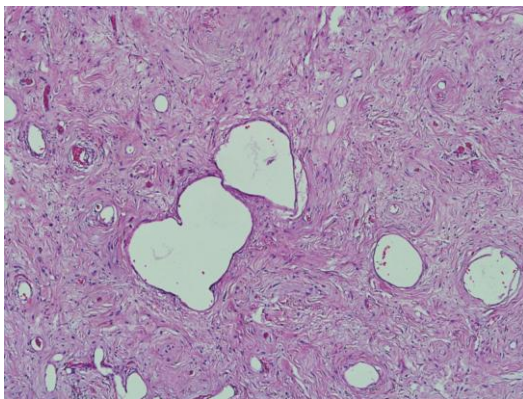

Fig.4 Spindle cell bundles with a variable size of sleeve-like vasculature were observed in pathology specimen. x600. H&E stain.

Intranuclear inclusions and longitudinal grooves were noted in the spindle cell component. The cytoplasm of these cells was mostly pale-eosinophilic. Thick and thin-capillary sized vessels were striking and representing hemangiopericytoma-like appearance due to the perivascular fibrosis and hyaline degeneration (**Fig.5**).

Perivascular lymphocytic aggregates were also prominent. Tumor represents hypocellular and hypercellular zones in some areas. Admixture of mature adipocytes was distributed in the lesion.

Immunohistochemically, spindle cells extensively and intensely expressed CD34 and had focal weak staining with SMA. There was no immunoreactivity with S100, CD117, EMA and desmin antibodies. A weak positivity in the

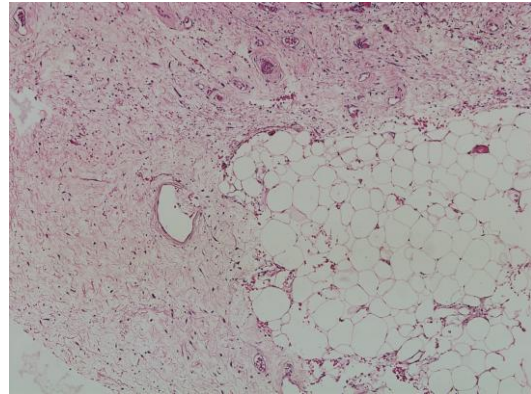

Fig.5 Myxoid–edematous stromal areas with a lipomatous differentiation. x400. Diff-Quik stain.

nucleus was seen with immunostaining for estrogen and progesterone receptors (**Fig.6**).

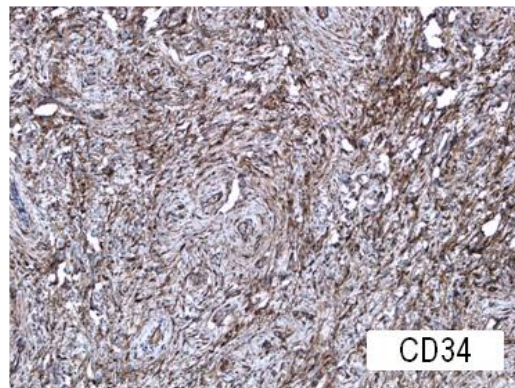

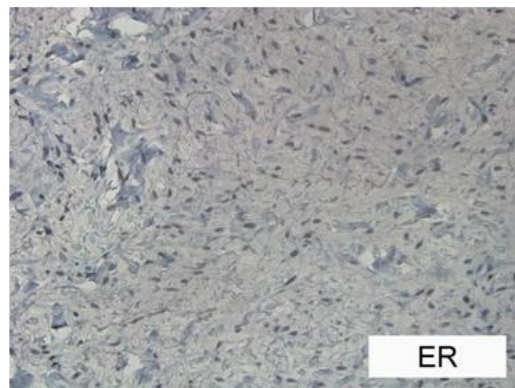

Fig.6 Immunohistochemistry method show typical positivity for CD34, ER and PR antigens. x400.

ANALYSIS AND DISCUSSION

Cellular angiofibroma was introduced by Nucci *et al.* in 1997 and it was accepted as a distinct entity from angiomfibroma in female³. The term AMF-like tumor in male was endorsed by Laskin *et al.*⁴. However, Iwasa and Fletcher supported that both cellular angiofibroma and AMF-like tumor are the same entities¹.

Although AMF-like tumor is a benign soft tissue neoplasm, there is a small group of cases of sarcomatous transformation reported in the literature^{5,6}. The tumor occurs in vulvo-vaginal region in women and inguino-scrotal/paratesticular region in men¹. Genetically, AMF-like tumor shows loss of chromosome 13 and 16 as in spindle cell lipoma and mammary-type myofibroblastoma which is considered a close kinship in all these entities⁷. The presence of lipomatous component was reported in few case reports^{2,3}.

Differential diagnosis encompasses AMF, spindle cell lipoma, solitary fibrous tumor, mammary-type myofibroblastoma and aggressive angiomixoma¹. However, in the current case all main spectrum of lipomatous tumors must be included in the differential diagnosis instead of the entities written above. Lipomatous tumors on cytology were assessed such as lipoma, lipoblastoma and atypical lipoma/liposarcoma⁸. All these entities have numerous variants as well as the non-lipomatous tumors which may also have lipomatous variants, being aware of the variants with academic concern instead of clinical significance, like in the present case. Well-differentiated liposarcoma/atypical lipomatous tumor is a malignant, non-metastazing tumor that if superficially localized it is named atypical lipomatous tumor, and if deeply-sited it is referred as well-differentiated liposarcoma⁹. Well-differentiated liposarcoma/atypical lipomatous tumor peak incidence is 60-70 years old and the most common sites are limbs and retroperitoneal region⁹. Moreover,

scrotal and paratesticular liposarcomas were also reported in the literature^{10,11}. Cytomorphology of atypical lipomatous tumor is a real challenge even in resection specimens, where the yield is generally poor and the stromal fragments are hardly seen in FNAC specimens¹². Mature adipocytes can easily be observed as well as a limited number of lipoblasts. Prominent nuclear atypia and arborizing vasculature are unusual findings¹². Spindle cell lipoma also should be considered in the differential diagnosis¹. This entity is seen in subcutaneous tissue of neck and shoulder area, and cytology shows bland cells, but might have nuclear irregularities or scarce intranuclear inclusions¹². Lack of atypical lipoblasts and capillary network as well as the absence of floret cells, ropy collagen fibers and mast cells helped in eliminating this entity^{8,12}.

Lipoblastoma is a benign neoplasm of embryonal fat tissue that usually occurs at 3 years of age, with a male predominance, and that can be seen in pelvic area. It is very uncommon in adults. Angiolipoma is a tumor of the second decade of life and it is commonly localized in forearm¹². Suggested characteristics of angiomylipoma such as pleomorphic endothelial cells and mast cells¹² were not detected in the current case.

Immunohistochemically, AMF-like tumor expresses CD 34 in 30%-60% of the cases. SMA and desmin antigens are not necessarily expressed⁹. Almost all cases of AMF-like tumor of male are negative for S100 and keratins immunostaining and positive for ER and PR immunostaining⁹.

In the current case, atypical lipoblasts and size of the subcutaneous lesion suggested atypical lipomatous tumor. After a detailed histopathology and immunohistochemical analysis of pathology specimens, diagnosis was turn out to AMF-like tumor of male.

The present case does nicely remind us a phenomenon paper “*The unpredictable fatty tumors*” of Sawyer et al that was published in 1968¹³. Although experienced evaluation of pathologist/cytopathologist, the diagnostic accuracy of lipomatous lesions still might be limited, as in the current example. To the best of our knowledge, this is the first case of lipomatous variant of AMF-like tumor of male on FNA that should help us to keep in mind that the variant of soft tissue tumors is evaluated as academic concern. However, considering the possibilities and clinical findings, even in the absence of molecular analysis, it might still be a great help to prevent the false positive for a giant mass as benign tumor, instead of sarcoma as in the current case.

REFERENCES

1. Iwasa Y, Fletcher CD. Cellular angiofibroma: clinicopathologic and immunohistochemical analysis of 51 cases. *Am J Surg Pathol.* 2004; 28(11):1426-35.
2. Shintaku M, Naitou M, Nakashima Y. Angiomyofibroblastoma-like tumor (lipomatous variant) of the inguinal region of a male patient. *Pathol Int.* 2002;52(9):619-22.
3. Laskin WB, Fetsch JF, Tavassoli FA. Angiomyofibroblastoma of the female genital tract: analysis of 17 cases including a lipomatous variant. *Hum Pathol.* 1997;28(9):1046-55.
4. Laskin WB, Fetsch JF, Mostofi FK. Angiomyofibroblastomalike tumor of the male genital tract: analysis of 11 cases with comparison to female angiomyofibroblastoma and spindle cell lipoma. *Am J Surg Pathol.* 1998;22(1):6-16.
5. Chen E, Fletcher CD. Cellular angiofibroma with atypia or sarcomatous transformation: clinicopathologic analysis of 13 cases. *Am J Surg Pathol.* 2010;34(5):707-14.
6. Ptaszynski K, Szumera-Cieckiewicz A, Bartczak A. Cellular angiofibroma with atypia or sarcomatous transformation - case description with literature review. *Pol J Pathol.* 2012;63(3): 207-11.
7. Hameed M, Clarke K, Amer HZ, mahmet K, Aisner S. Cellular angiofibroma is genetically similar to spindle cell lipoma: a case report. *Cancer Genet Cytogenet.* 2007;177(2):131-4.
8. Kapila K, Ghosal N, Gill SS, Verma K. Cytomorphology of lipomatous tumors of soft tissue. *Acta Cytol.* 2003;47(4):555-62.
9. Jo VY, Fletcher CD. WHO classification of soft tissue tumours: an update based on the 2013 (4th) edition. *Pathology.* 2014. 46(2):95-104.
10. Boland JM, Weiss SW, Oliveira AM, Erickson-Johnson ML, Folpe AL. Liposarcomas with mixed well-differentiated and pleomorphic features: a clinicopathologic study of 12 cases. *Am J Surg Pathol.* 2010; 34(6):837-43.
11. Montgomery E, Fisher C. Paratesticular liposarcoma: a clinicopathologic study. *Am J Surg Pathol.* 2003;27(1):40-7.
12. DeMay RM, *The Art and Science Of Cytopathology, 2nd Edition*; 2011. p. 649-656.
13. Sawyer KC, Sawyer RB, Lubchenco AE, Bramley WF, Fenton WC. The unpredictable fatty tumor. *Arch Surg.* 1968; 96(5): p. 773-85.